## **CASE REPORT and MINI REVIEW**

# Myopic traction maculopathy: Study with Spectral Domain Optical Coherence Tomography and review of the literature

### Konidaris V, Androudi S, Brazitikos P

1st Department of Ophthalmology, Aristotle University Eye Clinic, AHEPA Hospital, Thessaloniki, Greece

#### Abstract

**Aim:** To describe the tomographic findings of a case of myopic traction maculopathy using Spectral Domain Optical Coherence Tomography (SD-OCT) and present the results of its surgical intervention.

Design: Observational case report and review of the literature.

**Methods:** A 61-year-old male with metamorphopsia was examined clinically and with the use of SD-OCT. The diagnosis of myopic traction maculopathy was made. The patient underwent pars plana vitrectomy with removal of the vitreo-macular adhesions, the epiretinal and the internal limiting membrane.

**Results:** Visual acuity increased by two Snellen lines, metamorphopsia disappeared, macular morphology was improved and myopic traction maculopathy was resolved.

**Conclusions:** Imaging with SD-OCT is capable of documentation and measurement of the early stages of myopic traction maculopathy. Moreover, vitrectomy was beneficial for the visual and anatomic outcome of the patient. Hippokratia 2009; 13 (2): 110-113

Key words: myopic traction maculopathy; spectral domain optical coherence tomography

Corresponding author: Brazitikos Periklis, 62 Tsimiski street, 54622, Thessaloniki, Greece, e-mail: brazitik@otenet.gr

Myopia is a common optical aberration with increasing prevalence around the world. High myopia (>-6D) is a major cause of legal blindness in many developed countries<sup>1</sup>. In a study of visual disability in the United States, the National Eye Institute (1976) found myopia to be the fifth most frequent cause of impaired vision, the eighth most frequent cause of severe visual impairment, and the seventh most frequent cause of legal blindness<sup>2</sup>.

High myopia is associated with progressive anteroposterior elongation of the eye. As a result of that, various complications may develop, such as changes involving the sclera, retina, choroid, and optic nerve head<sup>2</sup>. The greater the myopia, the more likely are complications that can threaten vision. Ageing was also found an important factor in the development of maculopathy. Shin et al noted that the incidence of cases of myopia with maculopathy increased with the age<sup>3</sup>.

Clinically, the funduscopic changes associated with high myopia include straightened and stretched vessels, temporal peripapillary atrophic crescent, tilting of the optic disc, posterior staphyloma, lacquer cracks in the Bruch's membrane, geographic areas of retinal pigment epithelium and choroid atrophy, subretinal haemorrhage, and choroidal neovascularisation. With time and progression, traction and tension phenomena are observed. Maculopathy is the most common cause of visual loss in high myopic patients<sup>4</sup>.

The impact of myopic retinopathy on visual impairment is important because it is often bilateral and irreversible, and it frequently affects individuals during their productive years. However, the early stages of such damage are barely detectable by common diagnostic tools and are apparent only by using the optical coherence tomography (OCT)<sup>5,6</sup>. The use of OCT in large case series of high myopia has recently demonstrated that unsuspected posterior retinal anomalies affect up to one third of these eyes<sup>5,7</sup>. Panozzo and Mercanti<sup>7,8</sup> used for the first time the term "tractional myopic maculopathy" to refer to these pathologies, in a retrospective study on 218 eyes in which

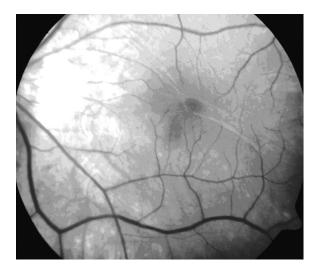

**Figure 1:** Fundus photography. The focal area of vitreomacular traction in myopic traction maculopathy is usually located outside the fovea.

epiretinal traction was found in 46% and retinal damages in 34%. Until 2004, many high myopic patients who exhibited central visual reduction without choroidal neovascularisation or any other cause that explained it were diagnosed with idiopathic myopic choroidosis.

Spectral domain OCT (SD-OCT) is a variant of the Stratus OCT. It creates higher speed and resolution scans of the retina compared to the previous technologies. More scans can be acquired to create three-dimensional images of retinal structures. These data cubes can be precisely registered with each other and with the fundus images. The clinician can view individual B-scans from the cube, or view all the slices together in an animated, "flythrough" sequence. Images have twice the axial resolution and are scanned in 1/75<sup>th</sup> of the time compared to the Stratus OCT. Improved resolution visualizes vitreoretinal features in greater detail. Higher scanning speed can be used to either shorten examination time or to increase the extent and detail of the retinal images.

The purpose of this study was to present a case with myopic traction maculopathy studied with SD-OCT, its associated complications, the treatment and the visual outcome.

#### **Case report**

A 61-year-old man presented to the consulting room with the complaint of metamorphopsia in the left eye. Vi-

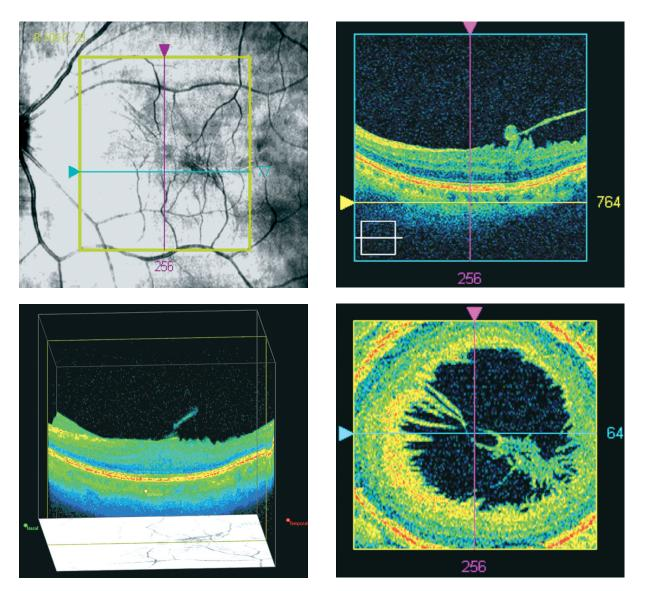

Figure 2: Preoperative images from the SD-OCT showing myopic traction maculopathy with epiretinal and vitreoretinal traction. Visual acuity is 5/10.

A: Precise location of pathology and placement of the scan.

B: Three dimensional image of the macular area in cubic form.

C: Cross section of the macular area. Partial detachment of the posterior hyaloid with continued attachment at the fovea.

**D**: Sagittal section in front of the internal limiting membrane indicating the vitreoretinal traction in the macular area.

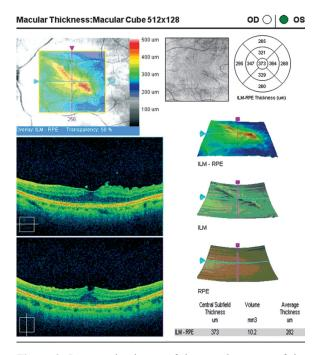

Figure 3: Preoperative image of the macular report of the SD-OCT. Horizontal and vertical crosshair line images indicate the retinal folding in the macular area.

sual acuity examination was performed on both eyes and yielded 8/10 -5.25 in the right eye and 5/10 -5.25 in the left eye. Amsler test was found positive in the left eye. Anterior chamber examination was unremarkable for both eyes. Dilated fundus examination and fundus photography revealed vitreomacular traction outside the fovea and an epiretinal membrane (ERM) in the left eye (Figure 1).

SD-OCT (Cirrus HD-OCT, Carl Zeiss Meditec, Inc.) demonstrated partial detachment of the posterior hyaloid in the left eve with continued attachment at the fovea, abnormal foveal contour and thickness, as well as an ERM. SD-OCT is a relatively new optical coherence tomography device that allows a three dimensional structural imaging of the retina; its advantages over the classical time domain OCT, include precise point-by-point registration of the entire posterior pole of the eye and reproducibility of each scan. With the use of SD-OCT the precise location of pathology was identified and three dimensional images of the macular area were obtained, revealing the vitreoretinal traction and the retinal folding as a result of the tangential traction of the ERM (Figure 2). Based on these SD-OCT findings, the diagnosis of myopic traction maculopathy was made.

The thickness values of the central five subfields showed a marked increase in retinal thickness corresponding to the thickness map (according to the Age Related Eye Disease Study (AREDS) subfields (Age-Related Eye Disease Study Group, 2005). Central foveal thickness was 373  $\mu$ m using the standard OCT macular mapping software (Figure 3).



**Figure 4:** Postoperative three-dimensional macular thickness map. One month after surgery, retinal thickening is reduced and traction is no longer visible. Visual acuity has increased to 7/10.

The decision for vitrectomy was made, to release the vitreomacular traction and remove the ERM. A standard 25-gauge 3-port pars plana vitrectomy was performed under local anaesthesia. The central vitreous core was first removed, paying particular attention to visualizing any vitreoretinal adhesions (focal or diffuse). Vitrectomy was then extended to the midperiphery. Brilliant blue G (Membran Blue, D.O.R.C.) was used for better visualization of the ERM and the internal limiting membrane (ILM). Focal or diffuse vitreoretinal adhesions were removed, as well as the epiretinal membrane. The ILM was finally removed in the macular area.

One month after surgery, the patient's vision has increased to 7/10 in the left eye and the Amsler test was negative. The release of the vitreomacular traction led to a stable anatomical recovery and visual improvement. Retinal thickness has decreased (Figure 4) and traction was no longer visible, neither in the fundus photography (Figure 5) nor in SD-OCT imaging (Figure 6).

#### Discussion

The posterior pole of highly myopic eyes is an environment in which chorioretinal stretching and atrophy

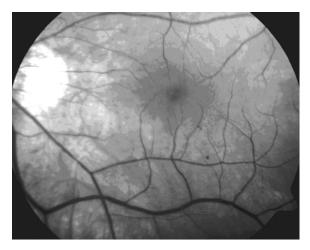

Figure 5: Post-operative fundus photography. Vitreomacular traction is released and imaging of the macula is normal.

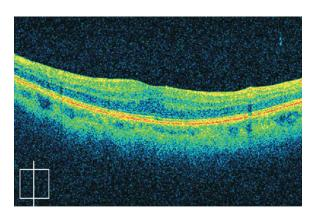

Figure 6: Vertical cross sectional image of the macular area one month after pars plana vitrectomy. The epiretinal and vitreomacular traction is released and the anatomical structure is normal. The macular morphology with retinal microfolds is improved and myopic traction maculopathy is completely resolved.

from marked scleral concavity and staphyloma are often associated with persistent vitreoretinal adhesions causing macular traction. The formation of macular hole and posterior retinal detachment are well-known advanced consequences of this unstable condition<sup>5,9</sup>.

The important role of vitreous traction is confirmed by the good results obtained by vitrectomy in cases of myopic foveal retinoschisis<sup>10</sup>.

Panozzo and Mercanti<sup>7,8</sup> in a study of 24 eyes with myopic traction maculopathy reported that twenty-three (95.8%) of 24 eyes treated with vitrectomy had complete and stable resolution of myopic traction maculopathy after a mean of 4.4 months. At OCT examination before surgery, all 24 eyes had foveal retinal swelling with separation between retinal layers, combined with foveal detachment in 5 eyes. In their study, mean visual improvement was 2.5 Snellen lines. Their conclusion was that vitrectomy without fluid/gas exchange leads to stable resolution of myopic traction maculopathy and good visual improvement.

This large retrospective case series of 24 highly myopic eyes with myopic traction maculopathy demonstrates that vitrectomy with release of vitreoretinal traction leads to stable anatomical recovery and visual improvement. Previously published smaller case series<sup>10,11</sup> and case reports have reported similar results.

The excellent and stable anatomical results after surgical release of traction demonstrate that this is the main cause of myopic traction maculopathy<sup>6,12</sup>.

In our study, the release of vitreofoveal attachment with restoration of smooth foveal contour shown by SD- OCT, correlated with resolution of symptoms. Traction from the posterior hyaloid attachment was causing visual distortion in the patient, as well as the anatomical distortion of the foveal contour seen with SD-OCT. This finding demonstrates that vitreomacular attachment may cause metamorphopsia. The improvement in visual acuity by two Snellen lines is similar to that described in literature in cases with high myopia that underwent surgical treatment<sup>7,8</sup>.

After the pars plana vitrectomy and the removal of the vitreoretinal adhesions and the ERM, the ILM was also removed. As demonstrated by Kwok et al<sup>11</sup> ILM peeling is probably not essential in eyes with myopic traction maculopathy, but the removal of the ILM remains an effective method for ascertaining the absence of any residual traction on the retinal surface.

Concluding, this case demonstrates that imaging with SD-OCT is capable of documentation and measurement of the early stages of myopic traction maculopathy. Moreover, it seems reasonable to consider surgery in eyes where this condition involves the macular area and is judged to be damaging or jeopardizing visual function.

#### References

- Saw SM, Katz J, Schein OD, et al. Epidemiology of myopia. Epidemiol Rev 1996; 18: 175-187
- Curtin BJ, ed. The myopias: basic science and clinical management. Philadelphia: Harper and Row; 1985. p. 7-10
- Shih YF, Ho TC, Hsiao CK, Lin LLK. Visual outcomes for high myopic patients with or without myopic maculopathy: a 10 year follow up study. Br J Ophthalmol 2006; 90: 546-550
- Kanski JJ. Degenerative myopia. In: Kanski JJ. Clinical Ophthalmology, a systematic approach. 6<sup>th</sup> eds. Ch. 17. Philadelphia: Elsevier; 2007. p. 654-655
- Takano M, Kishi S. Foveal retinoschisis and retinal detachment in severely myopic eyes with posterior staphyloma. Am J Ophthalmol. 1999; 128: 472-476
- Benhamou N, Massin P, Haouchine B, Erginay A, Gaudric A. Macular retinoschisis in highly myopic eyes. Am J Ophthalmol 2002; 133: 794-800
- Panozzo G, Mercanti A. Optical coherence tomography findings in myopic traction maculopathy. Arch Ophthalmol 2004; 122: 1455-1460
- Panozzo G, Mercanti A. Vitrectomy for Myopic Traction Maculopathy. Arch Ophthalmol 2007; 125: 767-772
- Tano Y. Pathologic myopia: where are we now? Am J Ophthalmol 2002; 134: 645-660
- Kobayashi H, Kishi S. Vitreous surgery for highly myopic eyes with foveal detachment and retinoschisis. Ophthalmology 2003; 110: 1702-1707
- Kwok AKH, Lai TYY, Yip WWK. Vitrectomy and gas tamponade without internal limiting membrane peeling for myopic foveoschisis. Br J Ophthalmol 2005; 89: 1180-1183
- Akiba J, Konno S, Yoshida A. Retinal detachment associated with a macular hole in severely myopic eyes. Am J Ophthalmol 1999; 128: 654-655